Tanaffos (2008) 7(4), 69-71 ©2008 NRITLD, National Research Institute of Tuberculosis and Lung Disease, Iran

Pulmonary Nodular Lesions in a Heart Transplant Recipient

Majid Marjani¹, Payam Tabarsi^{1,2}, Parvaneh Baghaei¹, Hossein Zargham Ahmadi ^{3,4}, Babak Sharif Kashani^{3,5}, Masoud Shamaei¹, Seyed Davood Mansouri^{1,4}

¹ Department of Infectious Disease, ² Mycobacteriology Rsearch Center, ³ Department of Cardiology and Cardiac Surgery, ³ Lung Transplantation Research Center, ⁵ Tobacco Prevention and Control Research Center, NRITLD, Shahid Beheshti University M.C. TEHRAN-IRAN.

WHAT IS YOUR DIAGNOSIS?

A diabetic 51-year-old man, recipient of a heart transplant due to cardio-myopathy was referred to our center. HCV, HIV, HBV, toxoplasma serology and PPD test were negative and CMV and EBV IgG were positive before transplantation.

His immunosuppressive regimen consisted of prednisolone, cyclosporine and azathioprine; the last was changed to cellcept on the 4th day. The patient was febrile for 2 days after transplantation. He was treated empirically with vancomycin, piperacillin- tazobactam and ciprofloxacin and received prophylactic ganciclovir and co-trimoxazole. An episode of acute renal failure with increased BUN and creatinine occurred. Renal replacement therapy was initiated from the 2nd day till the 6th day after transplantation. Coagulase negative Staphylococcus aureus was isolated from chest tube secretions (107 colony count). On the 7th day, due to bloody left pleural effusion a chest tube was inserted until the 16th day after transplantation. He received vancomycin and piperacillin- tazobactam when multiple nodular lesions were seen on the lung CT-Scan (Figure 1). A bronchoscopy was performed and itraconazole and high-dose co- trimoxazole were added to his drug regimen empirically. Pathological study of transbronchial lung biopsy (TBLB) revealed alveolar hemorrhage and hemosiderin-laden macrophages. Immunohistochemistry staining for pneumocystis was negative. On 21st day after transplantation, the patient was doing well and ready for discharge but nodular lesions had increased in size on the follow-up lung CT-Scan (Fig. 2). (Tanaffos 2008; 7(4): 69-71)

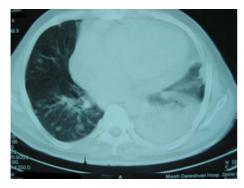

Figure 1. Lung CT-Scan 16th day after transplantation

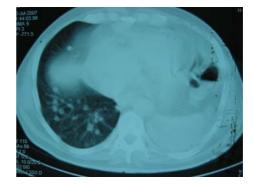

Figure 2. Lung CT-Scan 21st day after transplantation

Correspondence to: Mansoori SD

Address: NRITLD, Shaheed Bahonar Ave, Darabad, TEHRAN 19569, P.O:19575/154, IRAN

Email address: dmansouree@yahoo.com

Tanaffos (2008) 7(4), 70

©2008 NRITLD, National Research Institute of Tuberculosis and Lung Disease, Iran

Diagnosis: Pulmonary Aspergillosis

Serum level of Galactomannan for Aspergillus was strongly positive (1.8 ng/ml). Invasive pulmonary aspergillosis was suspected and itraconazole was replaced by voriconazole. Three days later, bronchoalveolar lavage sample revealed heavy growth of Aspergillus fumigatus. Brain CTscan showed no abnormality. Twelve days after antifungal therapy, the size of nodular lesions decreased significantly.

Invasive aspergillosis occurs in 3.3 to 14% of heart transplant recipients. Nearly 75% of the cases develop this condition 90 days after the transplantation, and mortality rate is high between 53 to 78%. Post transplant hemodialysis is an independent risk factor as in the presented case (1). Multiple pulmonary nodules are the most common radiological manifestation (2) with an upper lobe predilection and cavitation (3).

Galactomannan, a polysaccharide component in the cell wall of Aspergillus species is released into the circulation during the course of invasive disease(4). The galactomannan assay of serum has moderate accuracy for diagnosis of invasive aspergillosis, but it is more useful in neutropenic patients due to hematologic malignancy or hematopoietic cell transplantation than solid organ recipients (5). False positive results have been reported, related to the administration of piperacillintazobactam and amoxicillin-clavulanate (4, 6).

The value used as index cut-off for serum galactomannan EIA, has historically been 1.0 ng/ml but more recent studies suggest lower thresholds such as 0.5 or 0.7 (7).

Early initiation of antifungal therapy in highly suggestive cases of invasive aspergillosis is warranted while more investigation is conducted. For primary treatment of invasive pulmonary aspergillosis, intravenous or oral voriconazole is the preferred antifungal agent in most studies. (8)

The patient was treated with oral voriconazole for three months with excellent clinical response and improvement of lung lesions. (Fig. 3) He experienced a serious soft tissue infection and sepsis with Pseudomonas three months later that was treated early in the course of infection and was completely cured. He is in good condition now (18 months after transplantation).

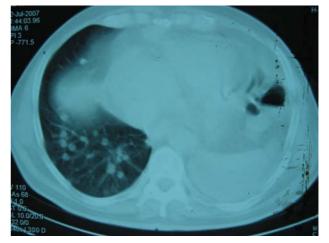

Figure 2. Lung CT-Scan 21st day after transplantation

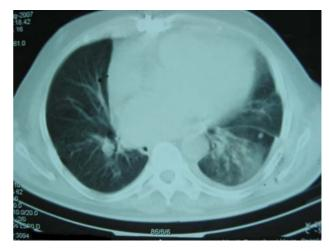

Figure 3. Lung CT-Scan one month after treatment

REFERENCES

- Singh N, Paterson DL. Aspergillus infections in transplant recipients. Clin Microbiol Rev 2005; 18 (1): 44-69.
- Montoya JG, Chaparro SV, Celis D, Cortés JA, Leung AN, Robbins RC, et al. Invasive aspergillosis in the setting of cardiac transplantation. Clin Infect Dis 2003; 37 Suppl 3: S281-92.
- Knollmann FD, Hummel M, Hetzer R, Felix R. CT of heart transplant recipients: spectrum of disease. Radiographics 2000; 20 (6): 1637-48.
- Silveira F, Paterson DL. Pulmonary fungal infections. Curr Opin Pulm Med 2005; 11 (3): 242-6.
- Pfeiffer CD, Fine JP, Safdar N. Diagnosis of invasive aspergillosis using a galactomannan assay: a meta-analysis. Clin Infect Dis 2006; 42 (10): 1417-27.

- Mattei D, Rapezzi D, Mordini N, Cuda F, Lo Nigro C, Musso M, et al. False-positive Aspergillus galactomannan enzyme-linked immunosorbent assay results in vivo during amoxicillin-clavulanic acid treatment. J Clin Microbiol 2004; 42 (11): 5362-3.
- Musher B, Fredricks D, Leisenring W, Balajee SA, Smith C, Marr KA. Aspergillus galactomannan enzyme immunoassay and quantitative PCR for diagnosis of invasive aspergillosis (12): 5517-22.
- Walsh TJ, Anaissie EJ, Denning DW, Herbrecht R, Kontoyiannis DP, Marr KA, et al. Treatment of aspergillosis: clinical practice guidelines of the Infectious Diseases Society of America. Clin Infect Dis 2008; 46 (3): 327-60.