Tanaffos (2008) 7(4), 60-63

©2008 NRITLD, National Research Institute of Tuberculosis and Lung Disease, Iran

# Pulmonary Alveolar Microlithiasis and Osteopetrosis

# Poopak Izadi <sup>1</sup>, Babak Izadi <sup>2</sup>, Maryam Amini <sup>3</sup>, Majid Keivani <sup>2</sup>

- <sup>1</sup> Department of Otolaryngology, Shahed University, <sup>2</sup> Department of Pathology, Kermanshah University of Medical Sciences,
- <sup>3</sup> Department of Infectious Disease, Shahed University, TEHRAN-IRAN.

### **ABSTRACT**

Pulmonary alveolar microlithiasis is a rare condition caused by deposition in the alveoli of the lungs by calcific consolidation called calcospherites. Its etiology and pathogenesis are obscure. Osteopetrosis is a heterogeneous group of inheritable conditions with a defect in bone resorption by osteoclasts.

We report a case of pulmonary alveolar microlithiasis associated with osteopetrosis, which was diagnosed incidentally by bone high density and generalized osteosclerosis on chest x-ray.

Association of these two diseases has not been reported before. (Tanaffos 2008; 7(4): 60-63)

Key words: Alveolar microlithiasis, Osteopetrosis, Hypercalcemia

## INTRODUCTION

Pulmonary alveolar microlithiasis is a rare idiopathic disease characterized by microliths or calcium deposits in the alveoli (1). It was first described by Harbitz in 1918 (2). Its etiology and pathogenesis remains unknown, and no effective treatment is available. Autosomal recessive inheritance has been shown and 50% of the cases are familial (3-5).

Osteopetrosis is a rare dysplasia of bone characterized by a defect in bone resorption by osteoclasts described by Albers- Schonberg. It occurs in two forms: The more severe autosomal recessive

n two forms: The more severe autosoma

Correspondence to: Izadi P
Address: Department of Otolaryngology, Shahed University, Tehran-Iran.

Email address: popakizadi@yahoo.com

Received: 4 March 2008 Accepted: 26 October 2008 or infantile pattern which is life-threatening in childhood and the more benign autosomal dominant form with little or no symptoms, and normal life expectancy (6-8).

Also, some intermediate or atypical forms by autosomal recessive inheritance have been reported. Radiological presentation includes generalized osteosclerosis.

We report a case of alveolar microlithiasis associated with osteopetrosis. Etiology of both diseases is obscure but genetic factors have been described in this regard. Presence of hypercalcemia, as an etiologic or predisposing factor may expedite the pathologic process of these conditions.

#### **CASE SUMMARIES**

An 8 year-old boy of consanguineous parents was admitted to the hospital for the first time due to nonproductive cough and progressive dyspnea of 2 months duration.

He was ill and cachectic with mild respiratory distress and tachycardia (PR=110/min). Temperature was 38.5°C. Diffuse crackles were present all over the lungs especially at the bases. A systolic murmur was detected near the apex of the heart. Neurological examination was normal. Blood indices were within the normal limit. Urinalysis and renal function tests were normal. Serum calcium level was higher than normal repeated examinations hypercalciuria was detected. Tuberculin skin test was negative. Arterial blood gas showed respiratory alkalosis due to tachypnea. In spirometry, pulmonary diffusion capacity was reduced. Acid-fast stain, culture of gastric contents and bronchoalveolar lavage for Mycobacterium tuberculosis were negative. Chest radiography revealed the presence of innumerable, widespread small nodules, diffusely involving both lungs, especially at the bases. Also, high density bones of the ribs and vertebrae were compatible with the diagnosis of osteopetrosis .Skull and vertebral column x-rays showed increased bone density and generalized osteosclerosis. On bone marrow biopsy, the medullary cavity was abnormally filled with primary spongiosa and fibrosis which confirmed the diagnosis. The paraffin sections of bronchoscopic lung biopsy stained by hematoxylin and eosin showed spherical calcified laminated bodies in the lumina of the alveoli. Brain CT-scan with and without contrast showed calcification in the petroclinoid ligament and around the tentorium hiatus. Echocardiography revealed mitral and tricuspid regurgitation calcification of the anterior leaflet of mitral valve. There was conductive hearing loss on audiometry due to otitis media with effusion. The patient was treated by conservative treatment for pulmonary infection, as well as oxygen therapy and low calcium diet.

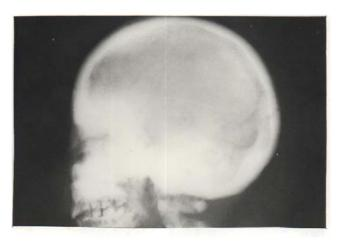

**Figure 1.** Skull x-ray shows diffuse sclerosis of the skull base and mastoid process.

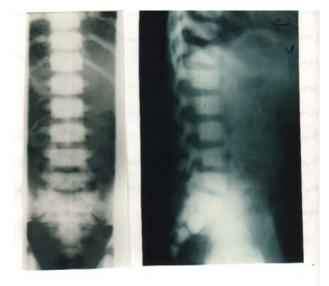

Figure 2. Generalized sclerosis is seen in the vertebrae.

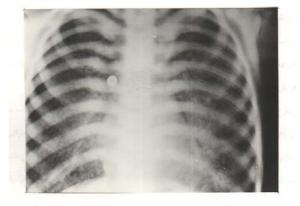

**Figure 3.** Chest x-ray shows bilateral diffuse micronodular calcified densities and high density ribs.

### **DISCUSSION**

Our case had characteristics of both pulmonary alveolar microlithiasis and osteopetrosis.

Pulmonary alveolar microlithiasis is a rare condition with unknown etiology and pathogenesis characterized by calcifications within the alveoli and a paucity of symptoms in contrast to the imaging findings. Hypothetical mechanisms that have been proposed include an inborn error of metabolism, an unusual response to unspecified pulmonary insult, an immune reaction to various irritants or acquired abnormality in calcium and phosphorus metabolism (9, 10). Autosomal recessive inheritance has been seen and 50% of cases are familial (3-5). About half the patients are asymptomatic. Non-productive cough and dyspnea are the most common presenting symptoms and usually occur late in the course of the disease. The chest radiograph shows bilateral, sandlike, micronodular calcified densities known as microliths or calcospherites (1, 11). The diagnosis is almost always made by the classic radiographic findings (12). Average age of patients is between 30 and 40 years old, but our patient was 8 years old and admitted with progressive pulmonary symptoms. Presence of hypercalcemia may precipitate the symptoms or can be an etiologic factor. Histopathology shows intra-alveolar calcospherites, which represent laminated calcium phosphate concretions (13, 14).

Osteopetrosis is a heterogeneous group of heritable conditions with a defect in bone resorption by osteoclasts. The clinical expression is variable and affected children usually have severe manifestations of abnormal bone remodeling, cranial nerve palsy, extramedullary hematopoiesis, susceptibility to infections, neurological impairment and hearing loss. Mildly affected patients may be asymptomatic (7,11,15,16,17) . The disease is classified as malignant, benign and intermediate. Our patient had the intermediate form of the disease which is

autosomal recessive and lacks severe signs such as bone marrow involvement, pancytopenia and hepatosplenomegaly.

There is no effective treatment for alveolar microlithiasis. Chelating agents and steroids are of no therapeutic value in this condition. Various therapies have been used in the treatment of osteopetrosis.

In our patient, the main problem was respiratory distress due to pulmonary alveolar microlithiasis, and unfortunately no effective treatments other than conservative treatments including control of infection, oxygen therapy and low calcium diet were administered.

#### **REFERENCES**

- Ortakoylu G, Ketenci A, Ayse B, Emel C, Nur U. Pulmonary alveolar microlithiasis. *Turkish Respiratory Journal* 2006; 7 (1): 34-7.
- Harbitz F. Extensive calcifications of the lungs as districts disease. Arch Intern Med 1918; 21: 139-46.
- Sosman MC, Dodd GD, Jones WD, Pillmore GU. The familial occurrence of pulmonary alveolar microlithiasis.
   Am J Roentgenol Radium Ther Nucl Med 1957; 77 (6): 947-1012.
- Karna G, Tanyol E, Gocmen A. Pulmonary alveolar microlithiasis (a case report). *Turk J Pediatr* 1988; 30: 61-
- Coskunsel M, Senyigit A, Buyuk bayram H. Familyer pulmoner alveolar mikrolitiazis. *Solunum Hastaliklari* 1997; 8: 475-83.
- Tolar J, Teitelbaum SL, Orchard PJ. Osteopetrosis. N Engl J Med 2004; 351 (27): 2839-49.
- 7. Gerritsen EJA. Autosomal recessive osteopetrosis. Variability of findings at diagnosis and during natural Course. *Pediatr* 1994; 93: 247-53.
- 8. Steward CG. Neurological aspects of osteopetrosis. Neuropathol Appl Neurobiol 2003; 29 (2): 87-97.
- Barbolini G, Rossi G, Bisetti A. Pulmonary alveolar microlithiasis. N Engl J Med 2002; 347 (1): 69-70.

- Mariotta S, Ricci A, Papale M, De Clementi F, Sposato B, Guidi L, et al. Pulmonary alveolar microlithiasis: report on 576 cases published in the literature. Sarcoidosis Vasc Diffuse Lung Dis 2004; 21 (3): 173-81.
- Chan ED, Morales DV, Welsh CH, McDermott MT, Schwarz MI. Calcium deposition with or without bone formation in the lung. *Am J Respir Crit Care Med* 2002; 165 (12): 1654-69.
- 12. Sicenica T, Fiehler PC. A patient with palpitations and bilateral pulmonary infiltrates. *Chest* 2001; 119 (6): 1951-2
- Palombini BC, da Silva Porto N, Wallau CU, Camargo JJ. Bronchopulmonary lavage in alveolar microlithiasis. *Chest* 1981; 80 (2): 242-3.

- Bogart SD. Disseminated pulmonary calcinosis with pulmonary alveolar microlithiasis. N Y State J Med 1980; 80 (8): 1283-4.
- Puy MC, Rodríguez-Arias JM, Casan P. Pulmonary calcifications and chronic kidney failure. Arch Bronconeumol 2007; 43 (6): 349-51.
- Charles JM, Key LL. Developmental spectrum of children with congenital osteopetrosis. *J Pediatr* 1998; 132 (2): 371-4
- Abinun M, Newson T, Rowe PW, Flood TJ, Cant AJ. Importance of neurological assessment before bone marrow transplantation for osteopetrosis. *Arch Dis Child* 1999; 80
   (3): 273-4.